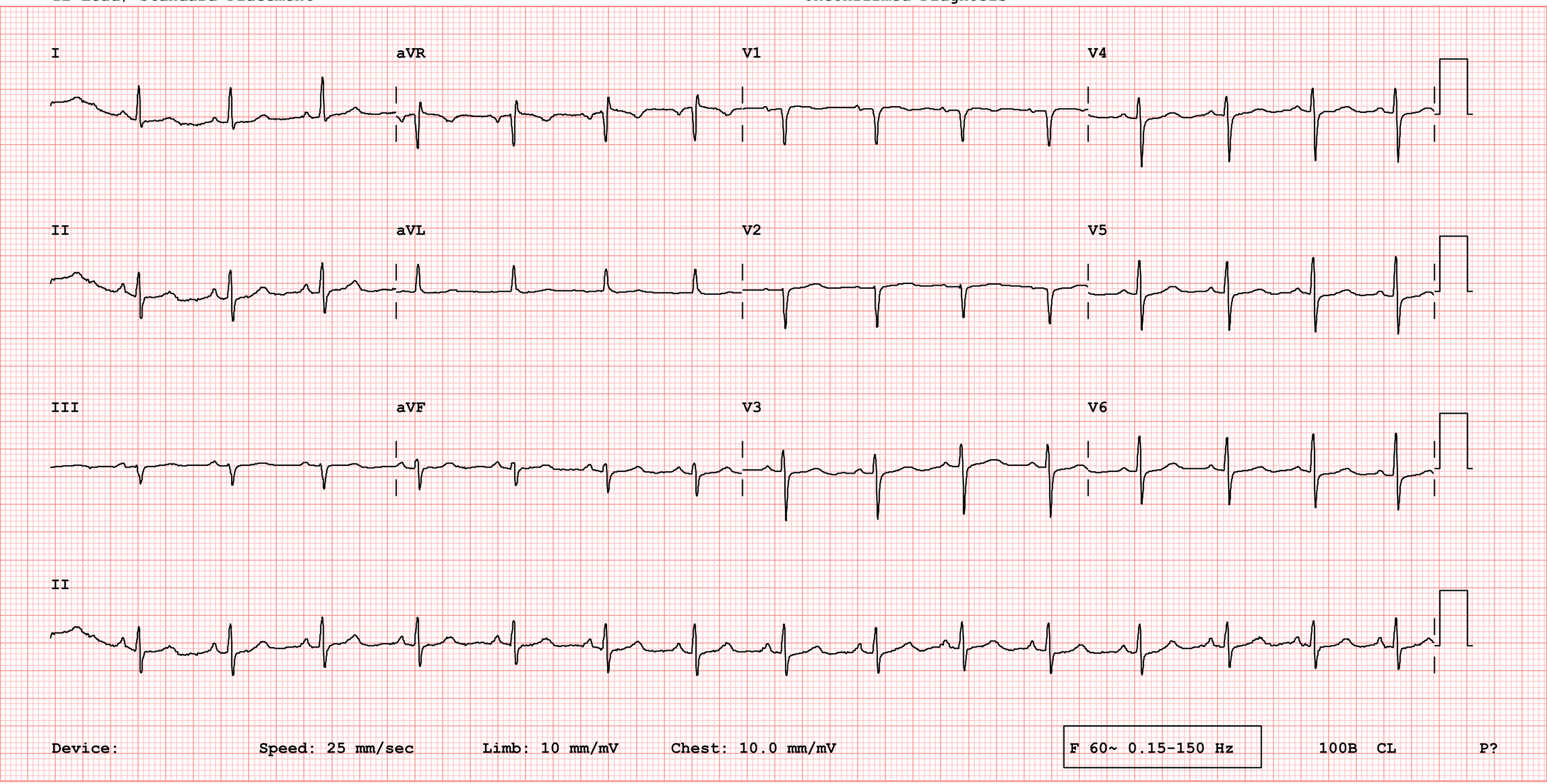
PALAKURTHY PADMA 25/12/2021 12:10:05

39 Years Female SRINIVASA HEART CENTRE,HNK,WGL.

Rate	92	. SINUS RHYTHM	normal P axis, V-rate 50- 99
RR	652	. PROBABLE ANTEROSEPTAL INFARCT, OLD	Q >30mS & abn ST-T, V1-V2
PR	141		
QRSD	75		
QT	353		
QTcB	437		
QTcF	407		
--AXIS--			
P	56		
QRS	-12		
T	50		

- ABNORMAL ECG -

12 Lead; Standard Placement Unconfirmed Diagnosis



Device: Speed: 25 mm/sec Limb: 10 mm/mV Chest: 10.0 mm/mV F 60~ 0.15-150 Hz 100B CL P?